Fig. 1



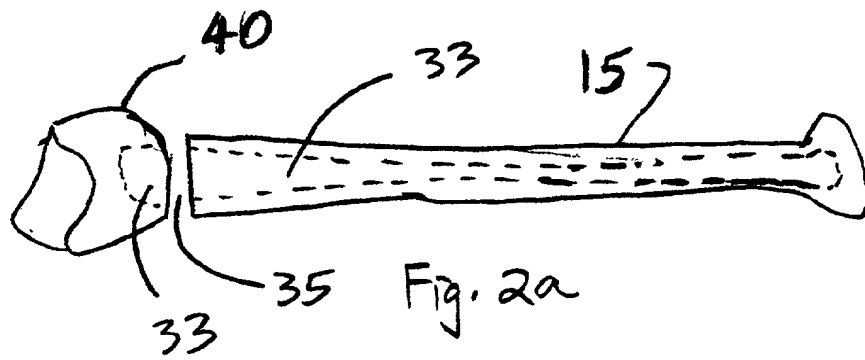

# GENERIC Fracture Classification

## Distal Radius

Type

(LAT) PATTERN (PA view)

A  
EXTRA ARTICULAR



Fig. 2b

B  
MARGINAL

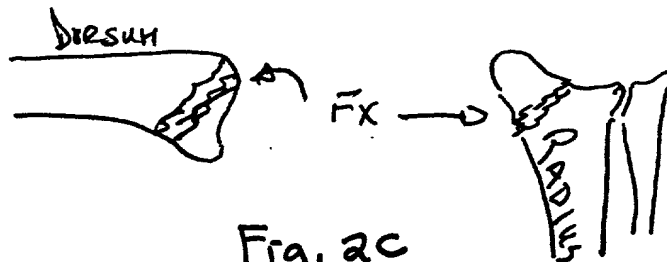

Fig. 2c

C  
INTRA ARTICULAR

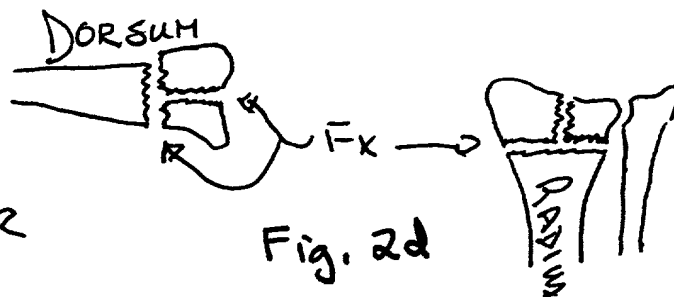

Fig. 2d



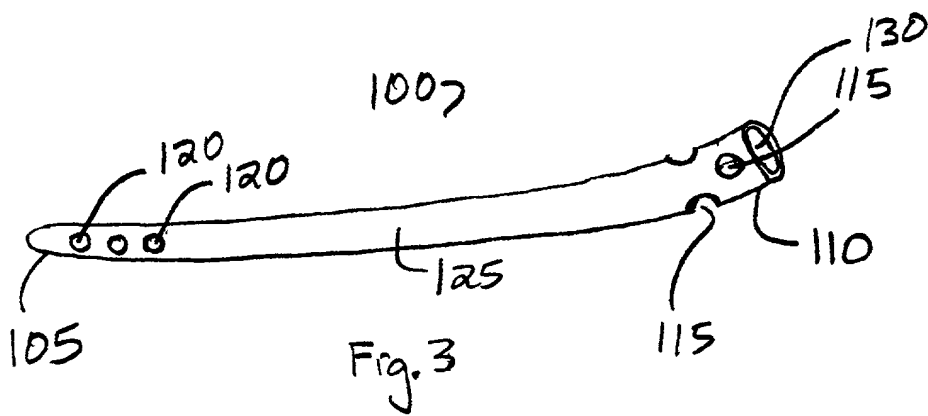

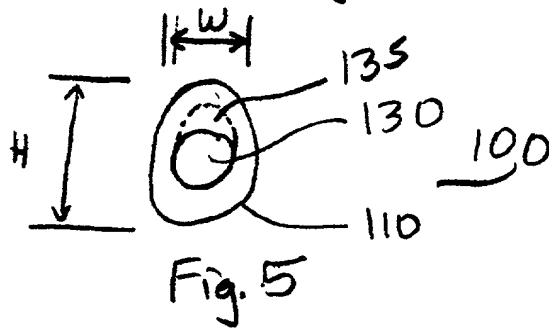

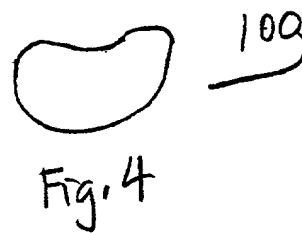

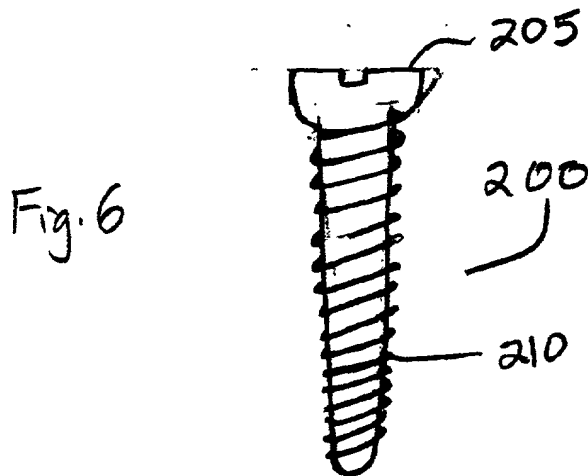

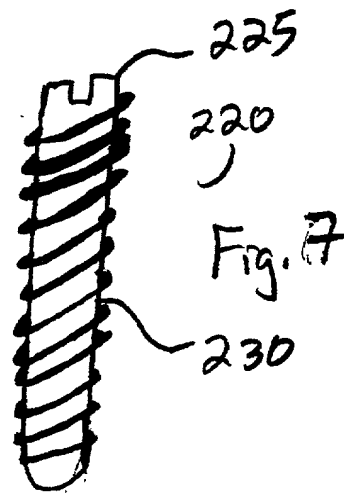

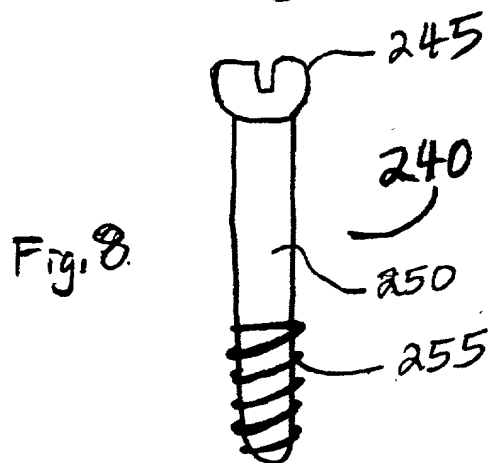

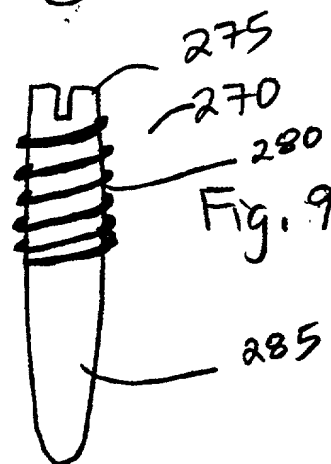

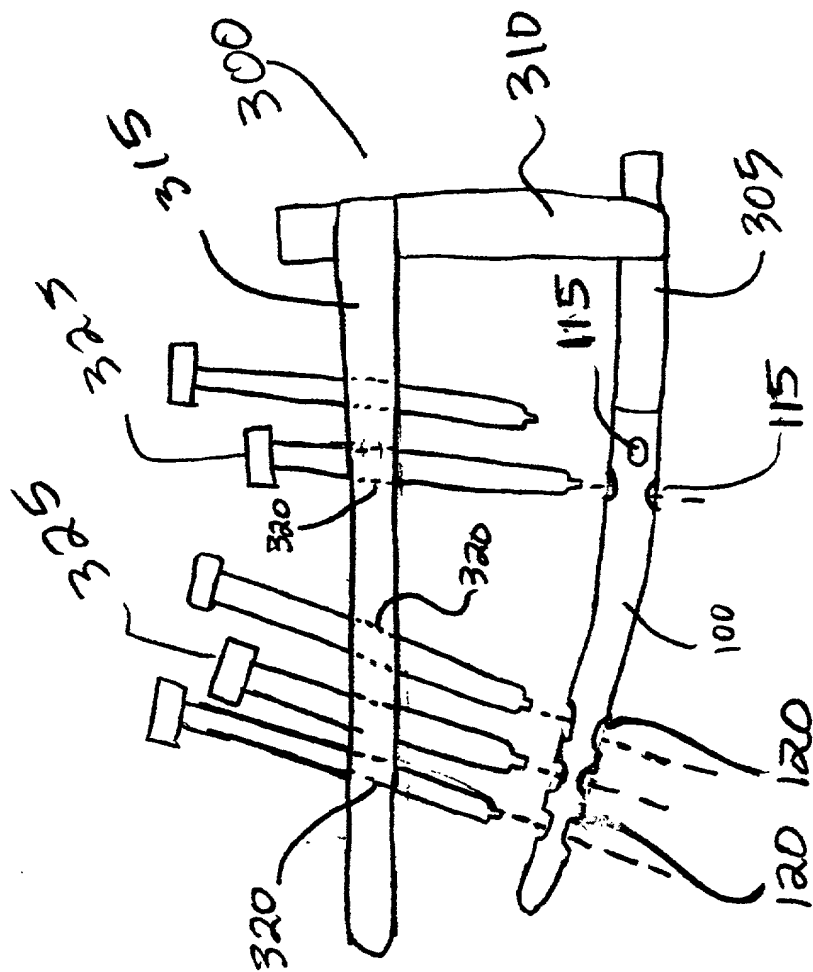

Fig. 10



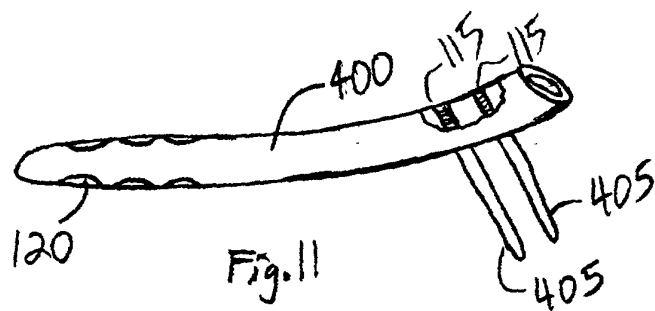

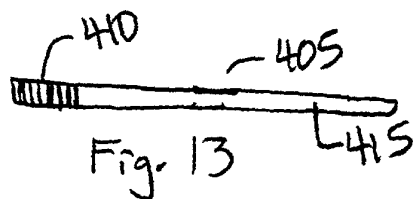

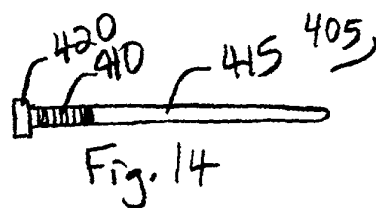

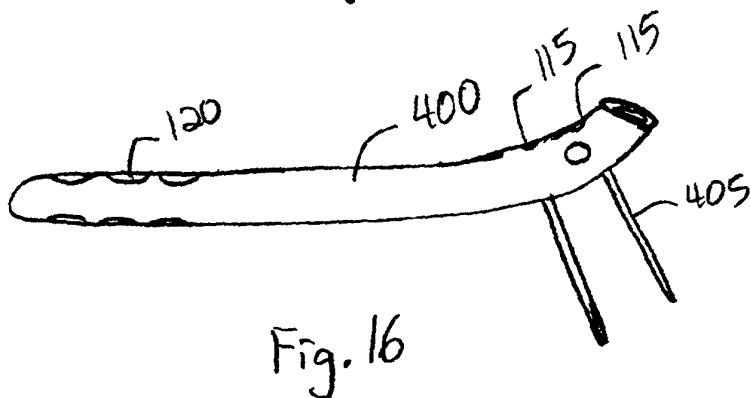

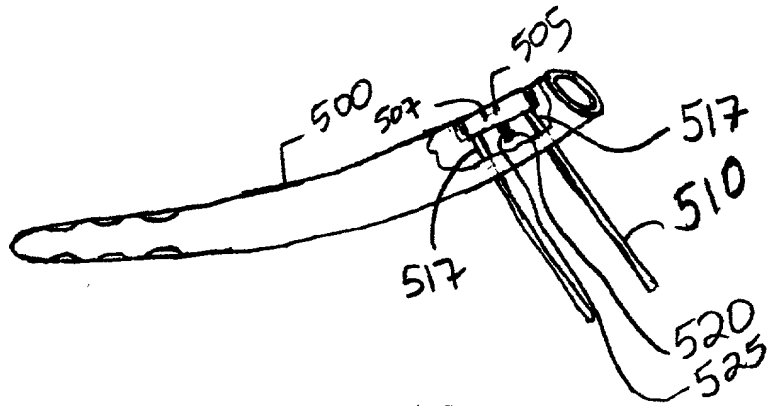

Fig. 17

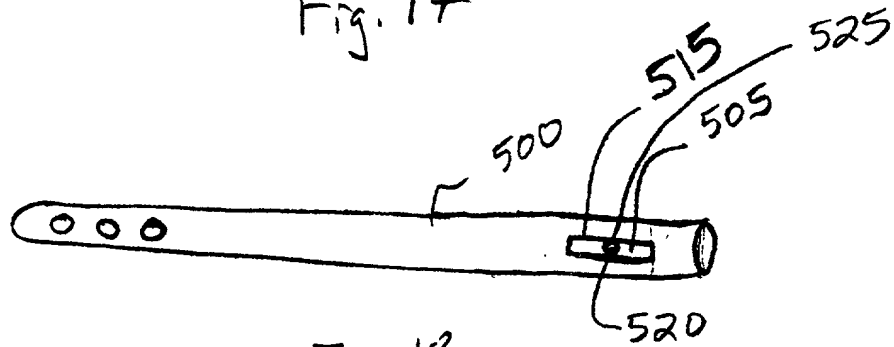

Fig. 18

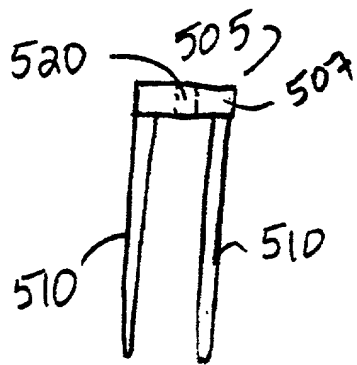

Fig. 19

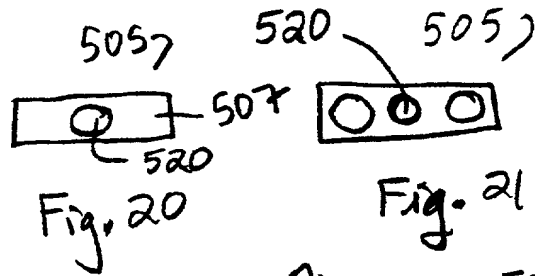

Fig. 20

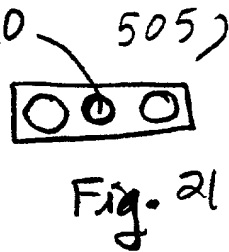

Fig. 21

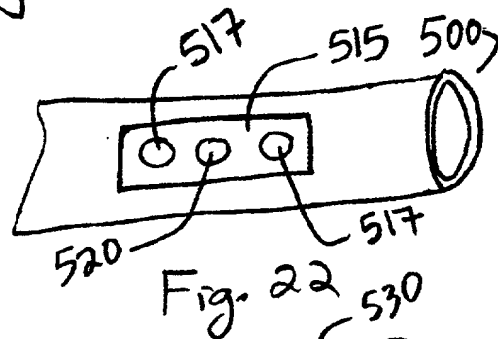

Fig. 22

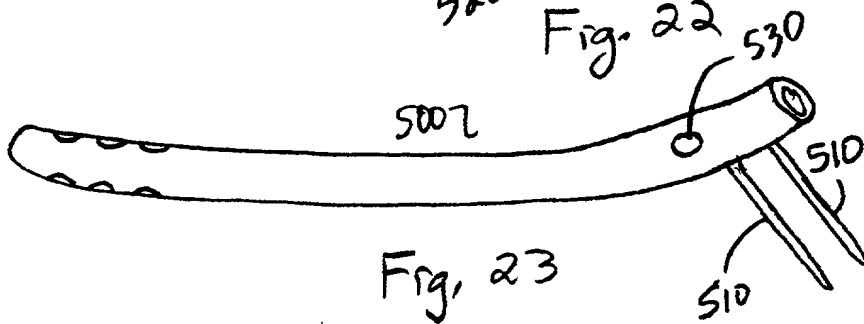

Fig. 23









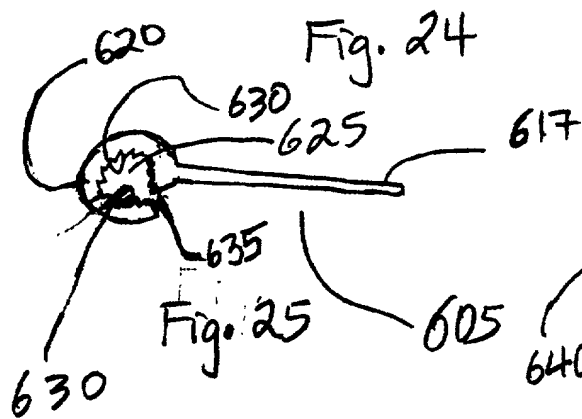

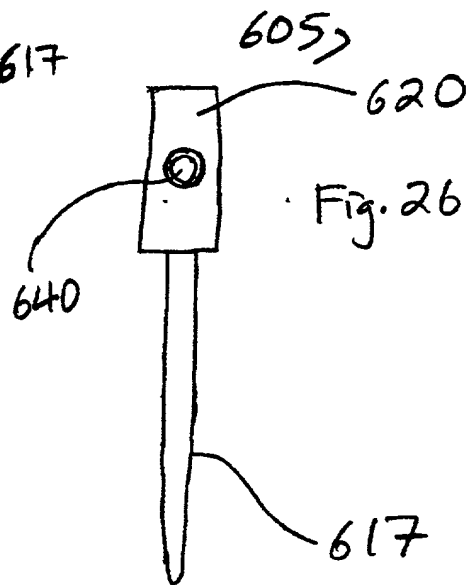

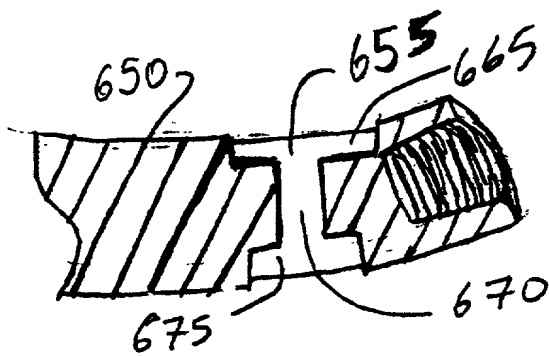

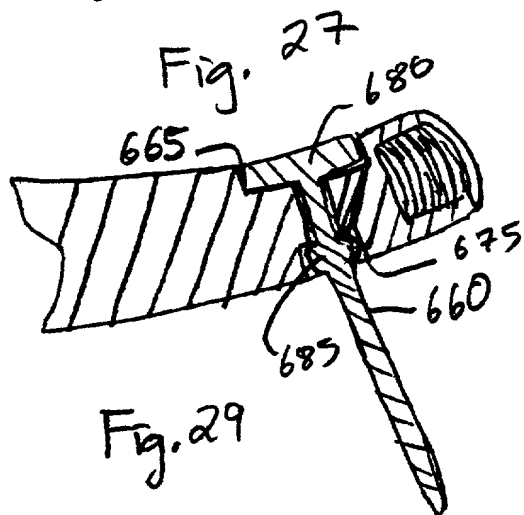

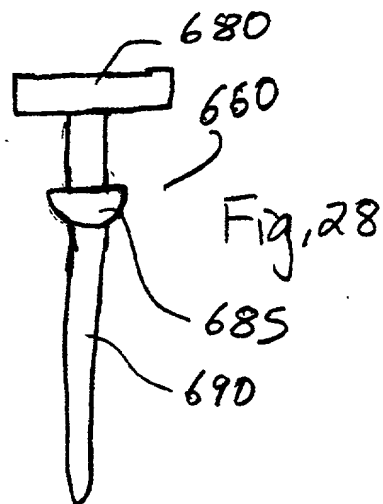

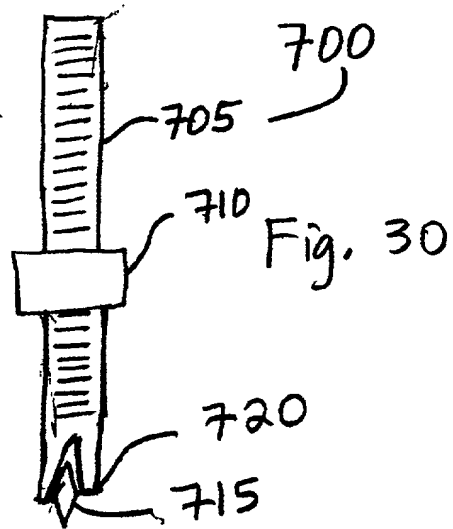

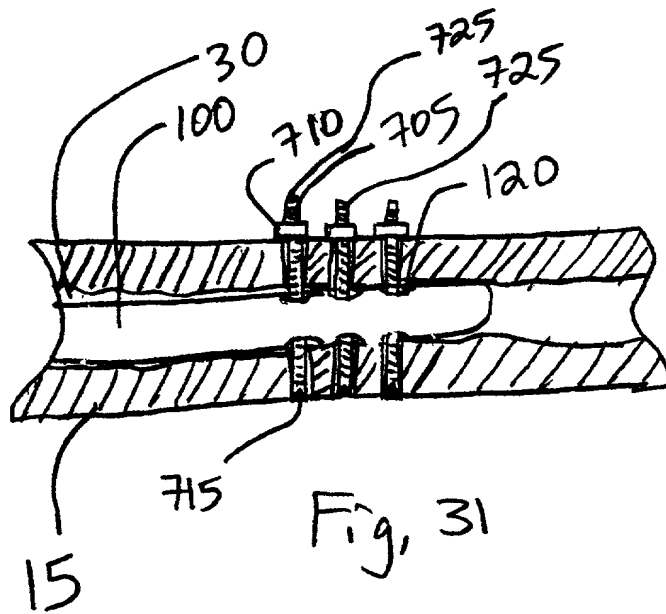

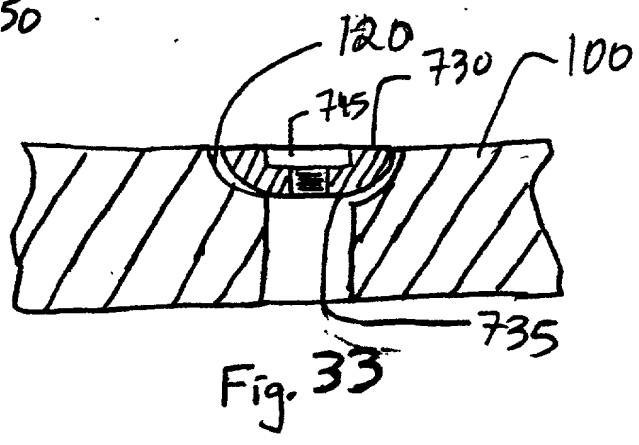

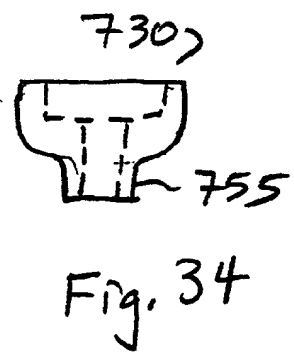

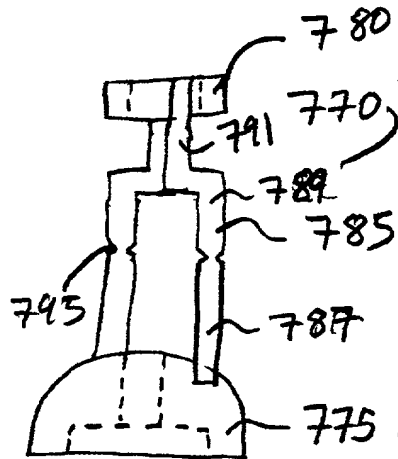

Fig. 35

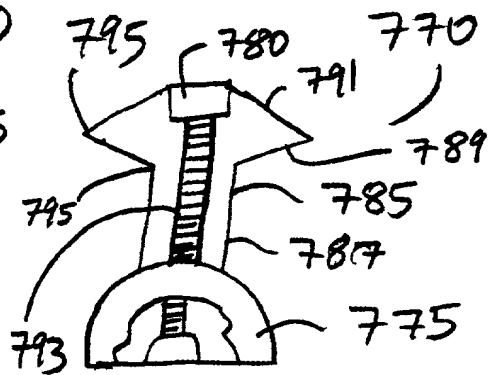

Fig. 36

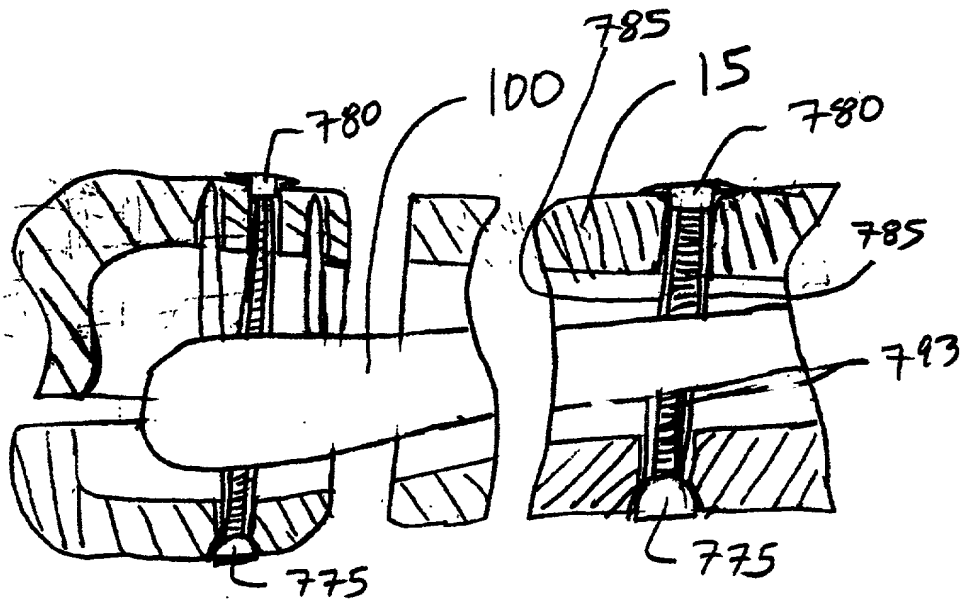

Fig. 37



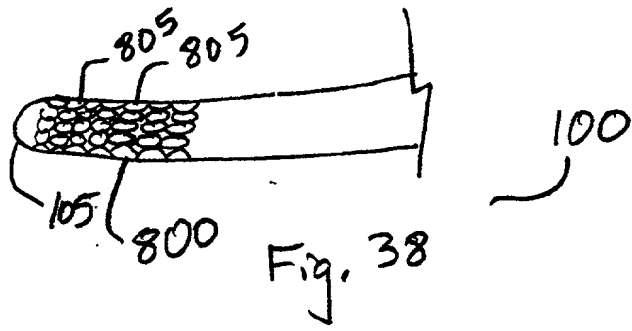

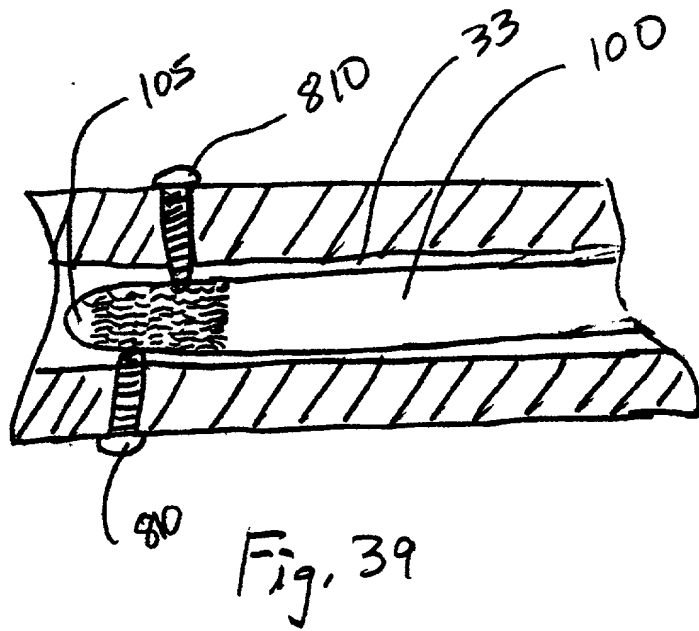

Patented Feb 22, 2006

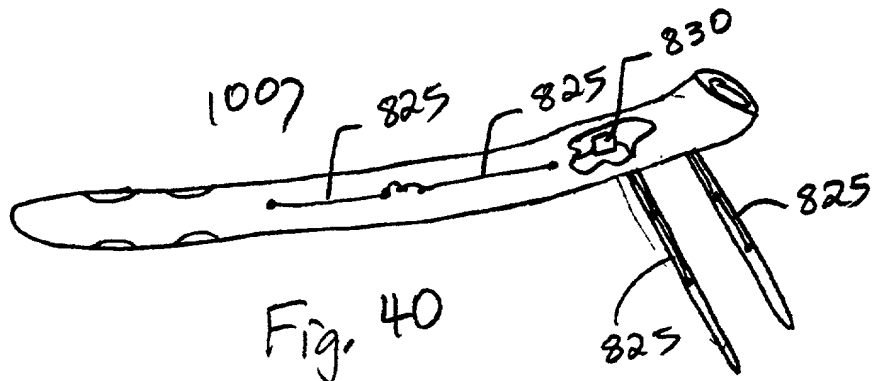

Fig. 40

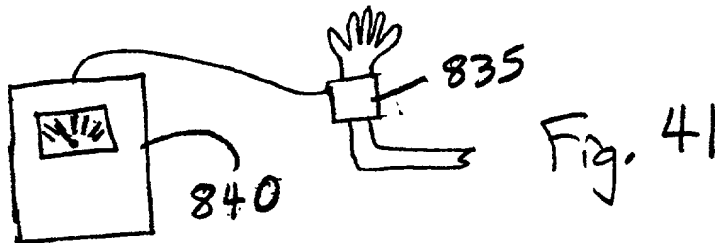

Fig. 41

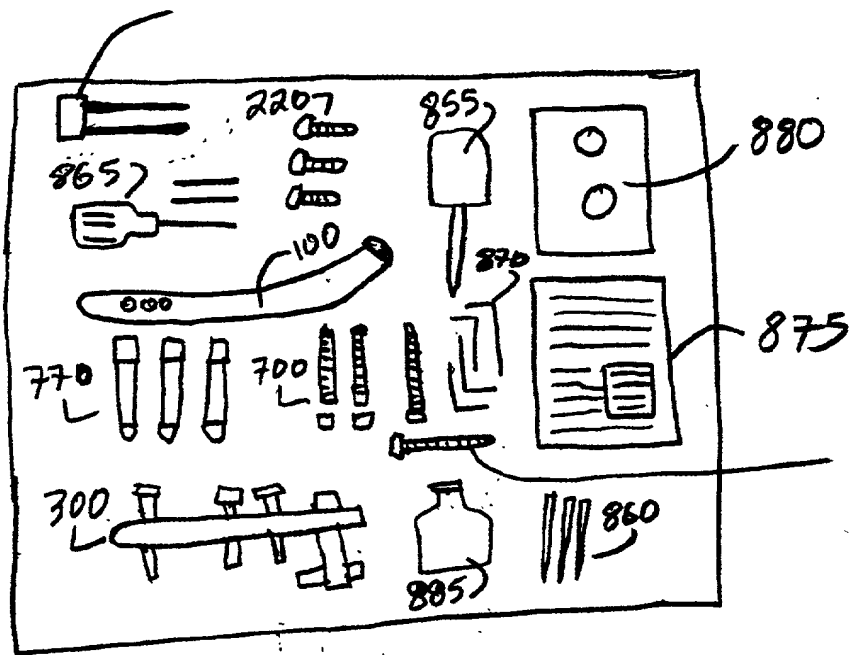

Fig. 42